Röntgen status pre-op

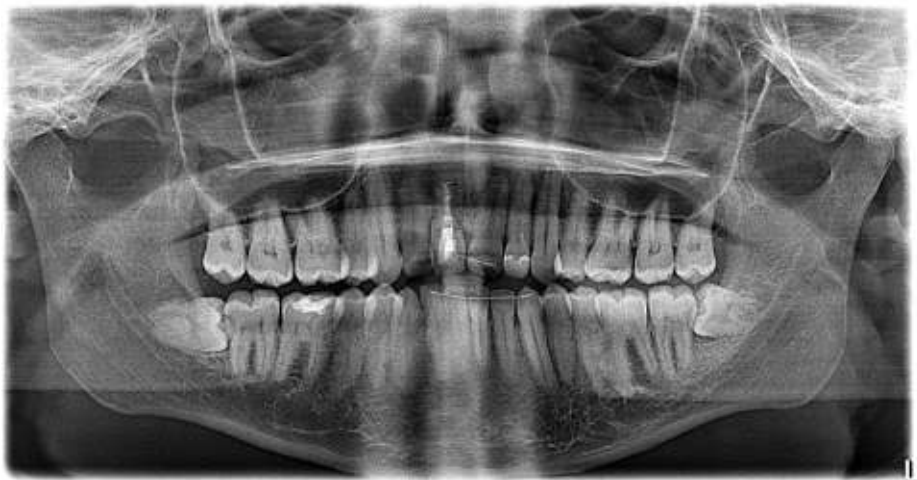

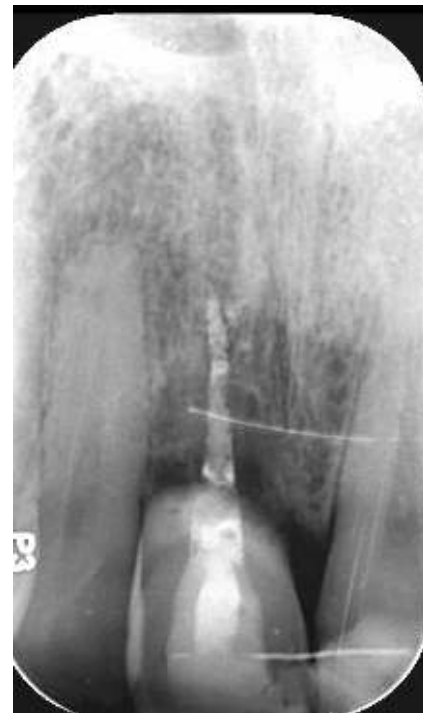

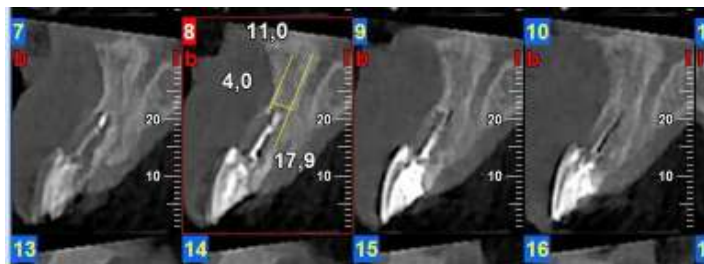

Röntgen status pre-op



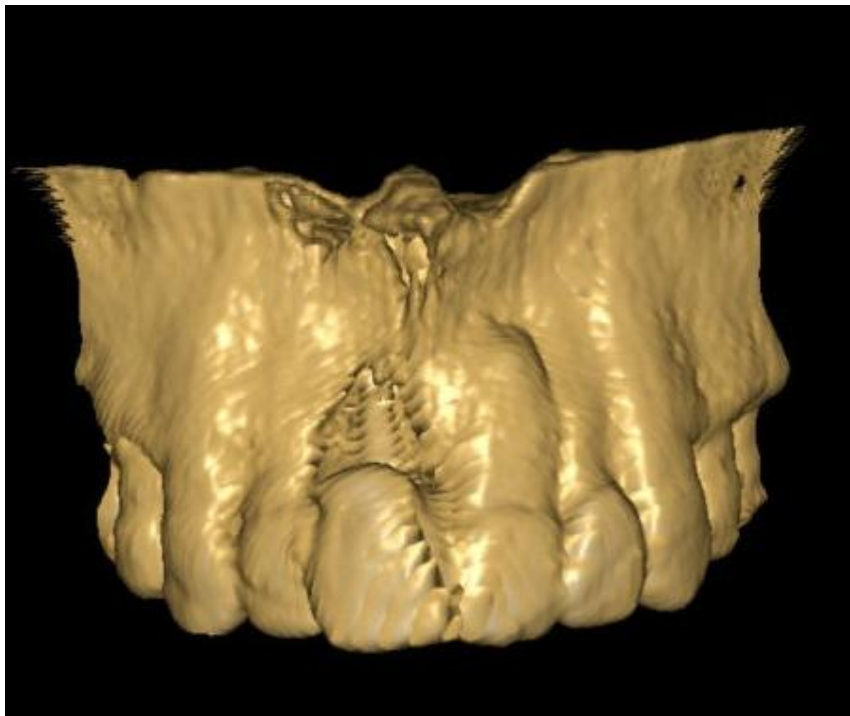

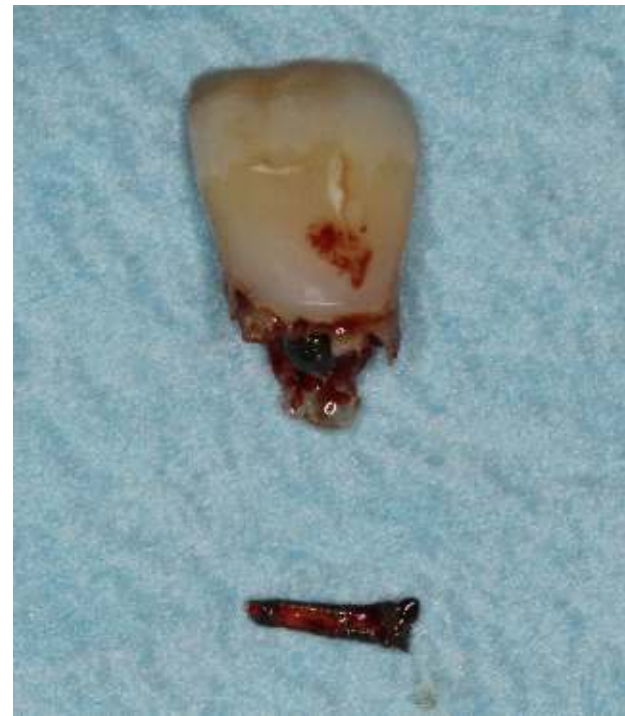

Geëxtraheerd element



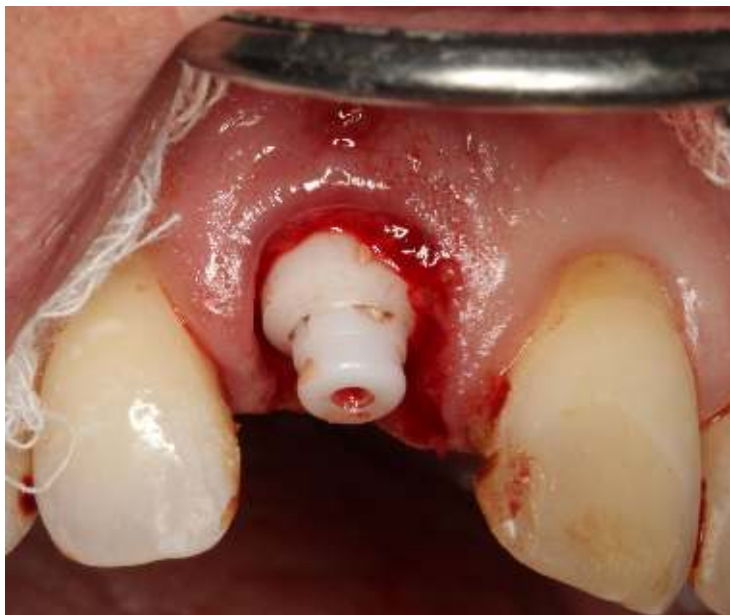

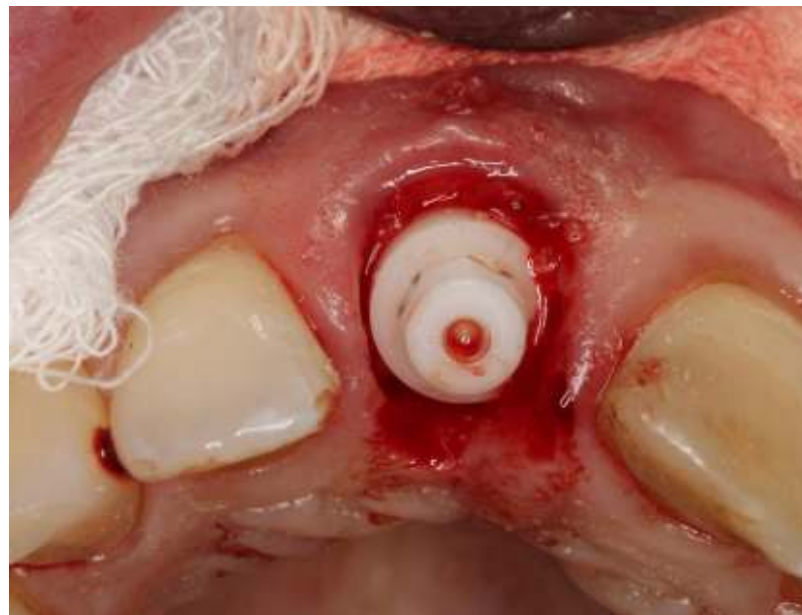

Buccal gap gevuld met A-PRF

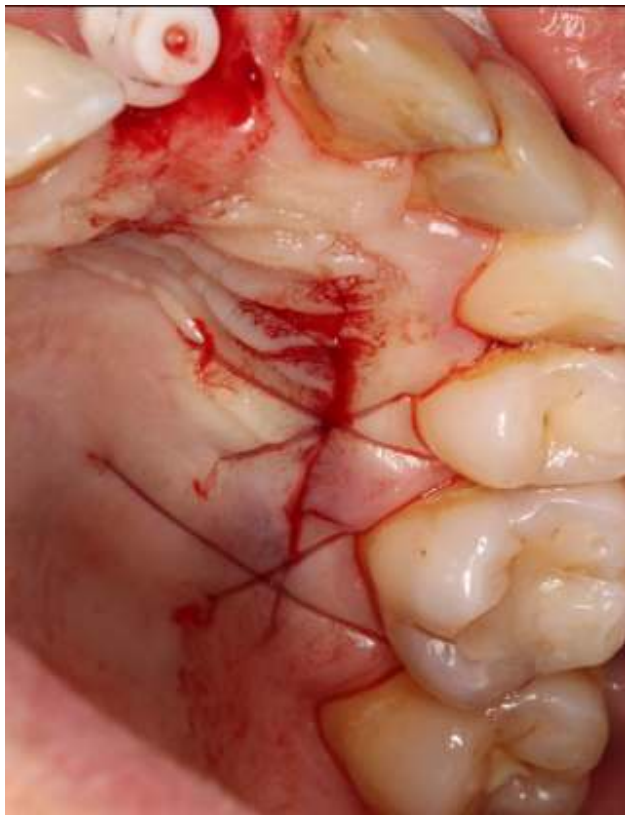

Donorsite



Connective tissue graft
Platelet rich fibrine
Connective tissue graft





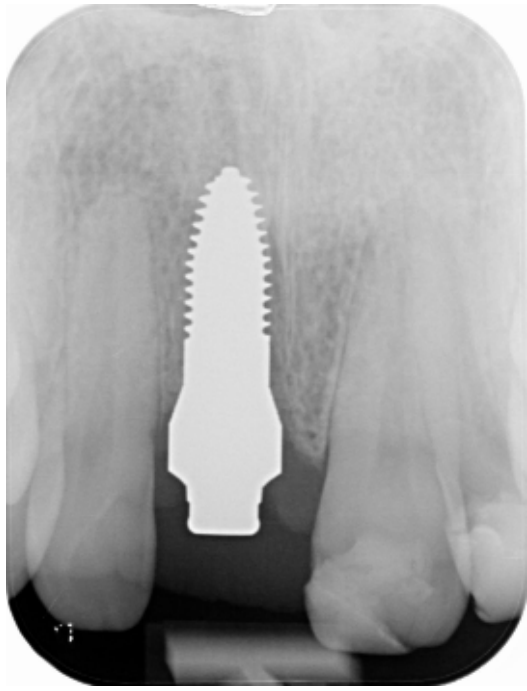

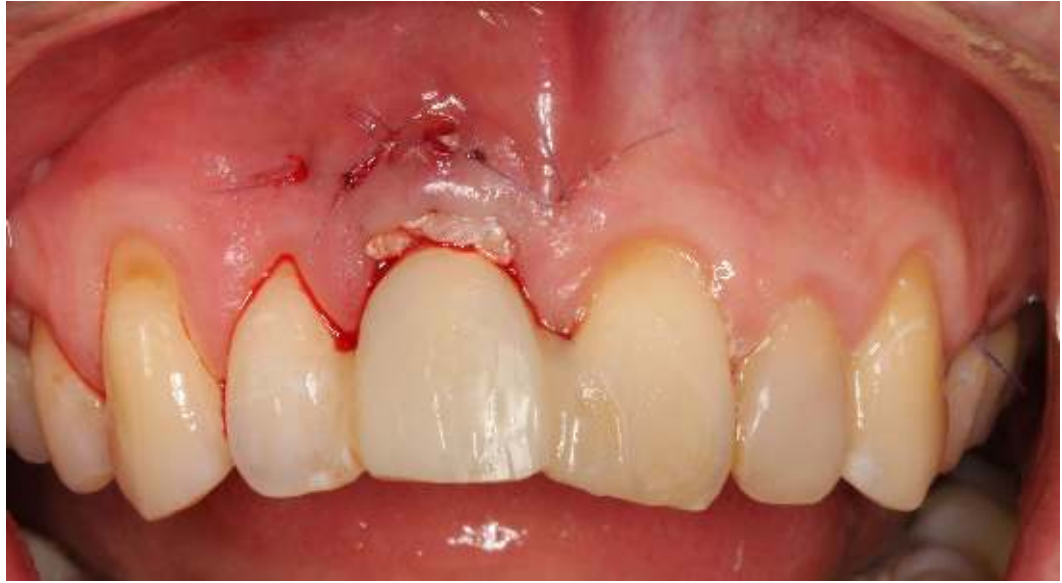

Röntgen post-op / klinisch beeld post-op



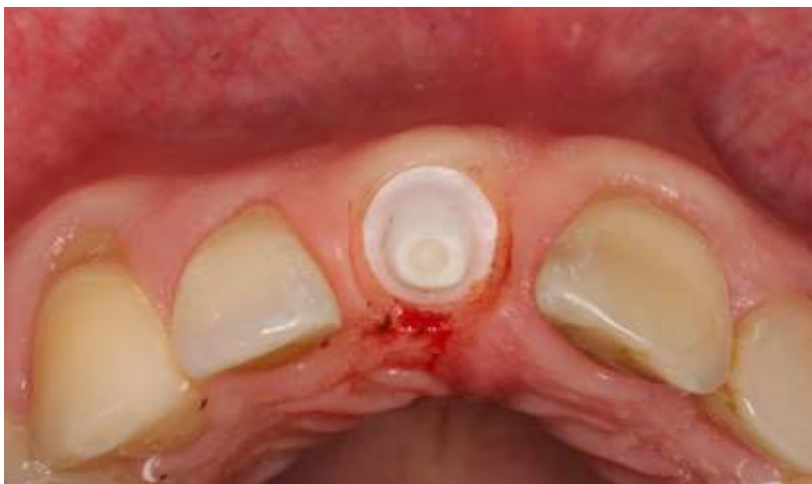

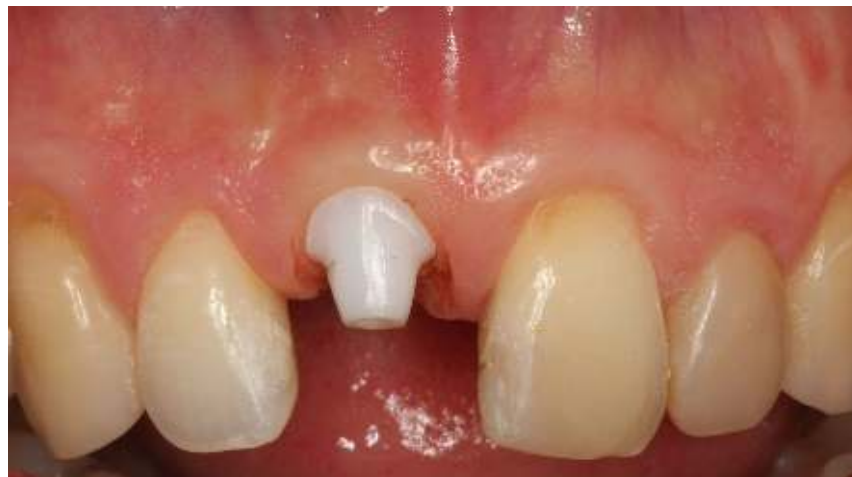

Implantaat preparatie + soft tissue na preparatie



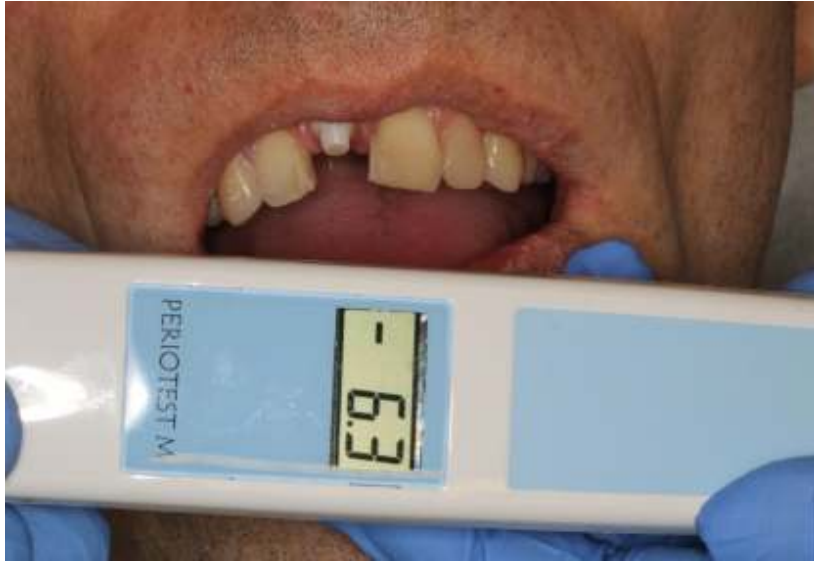

Implant stability test
ISQ



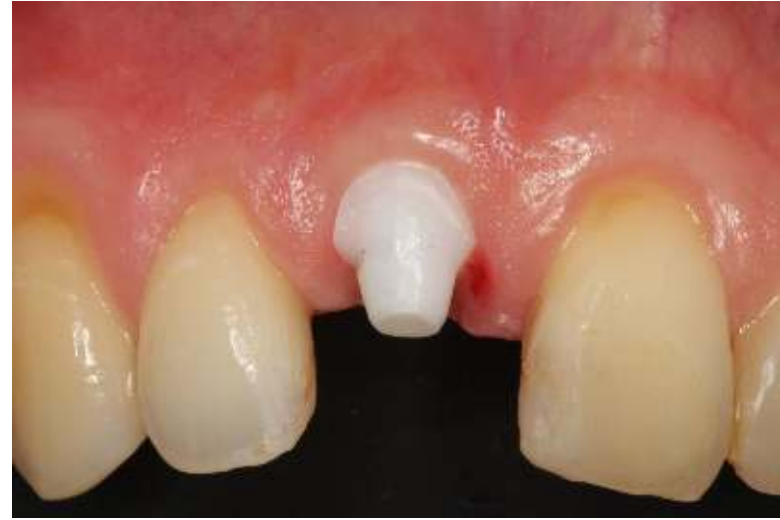

Soft tissue tijdens
plaatsen kroon

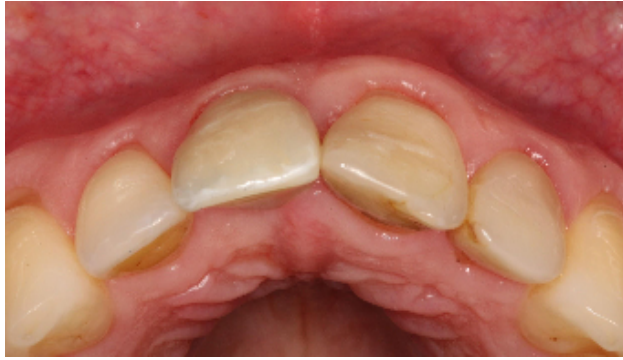

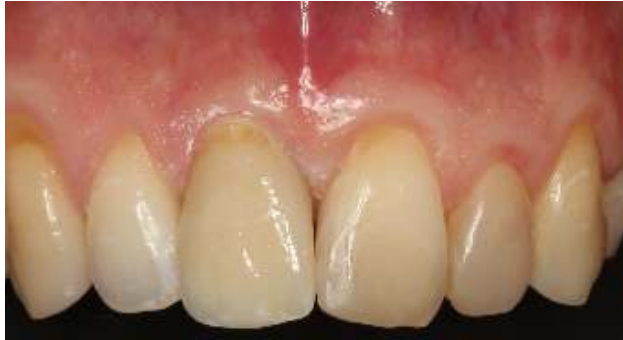

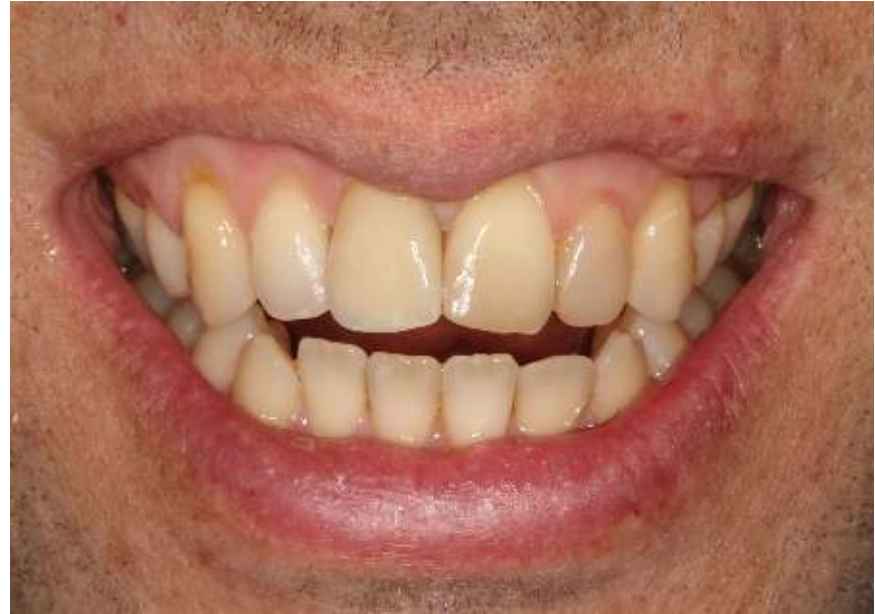



Kroon in situ



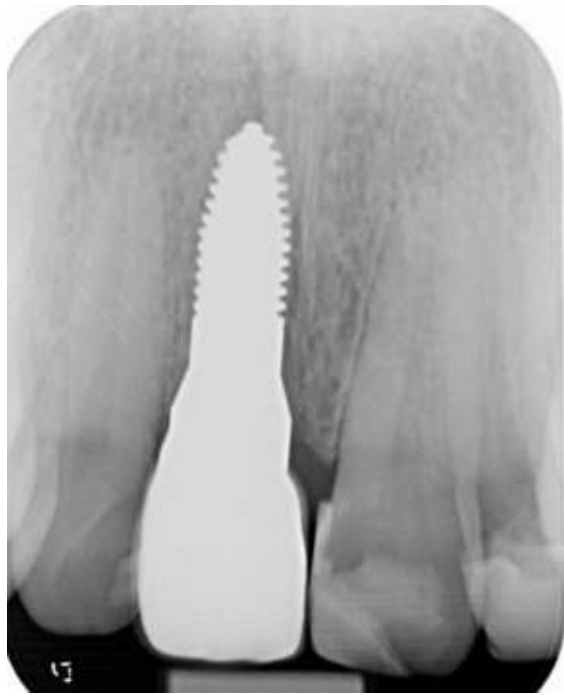

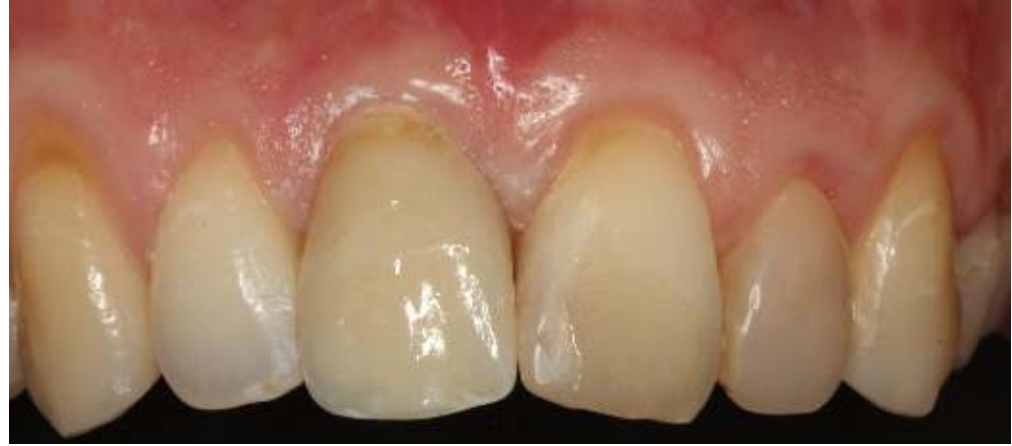

Röntgen na plaatsen kroon / soft tissue na 4 maanden



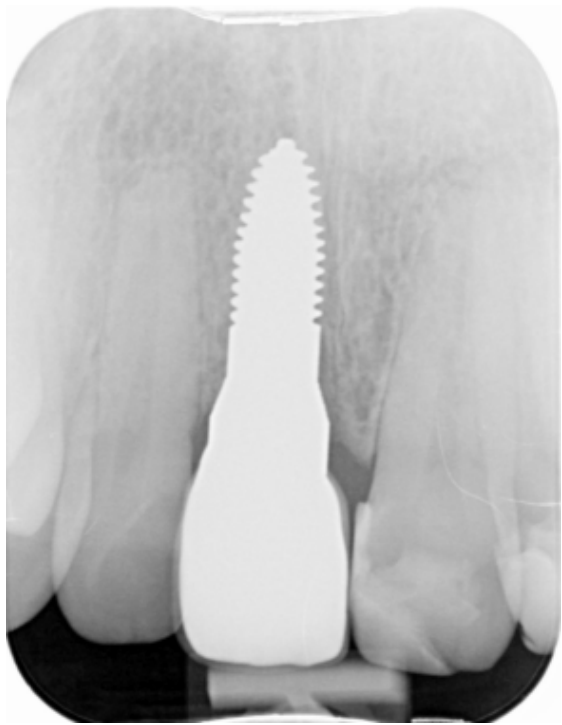

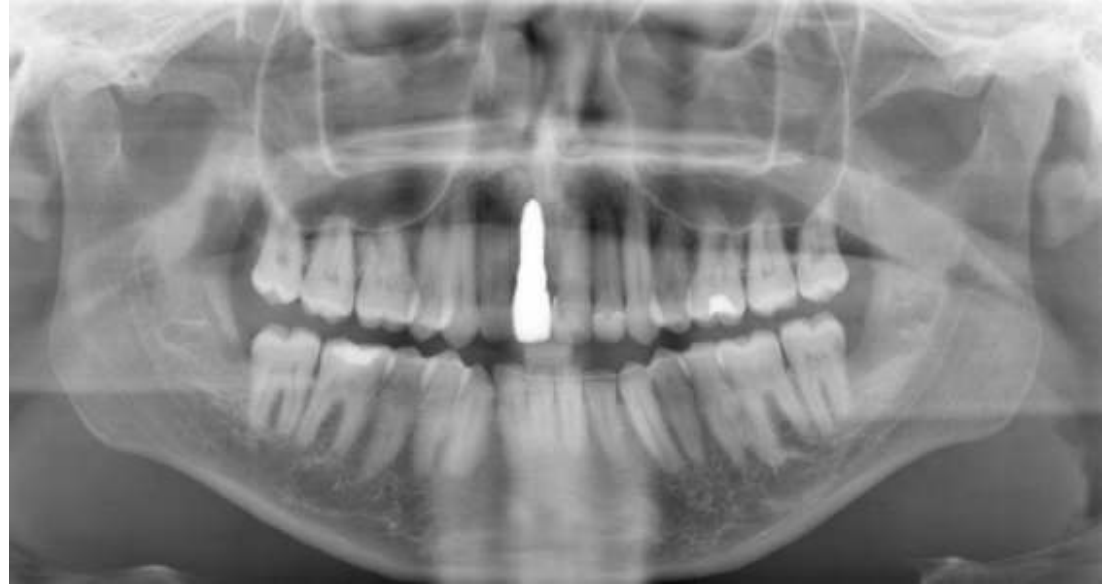

6 maanden follow up



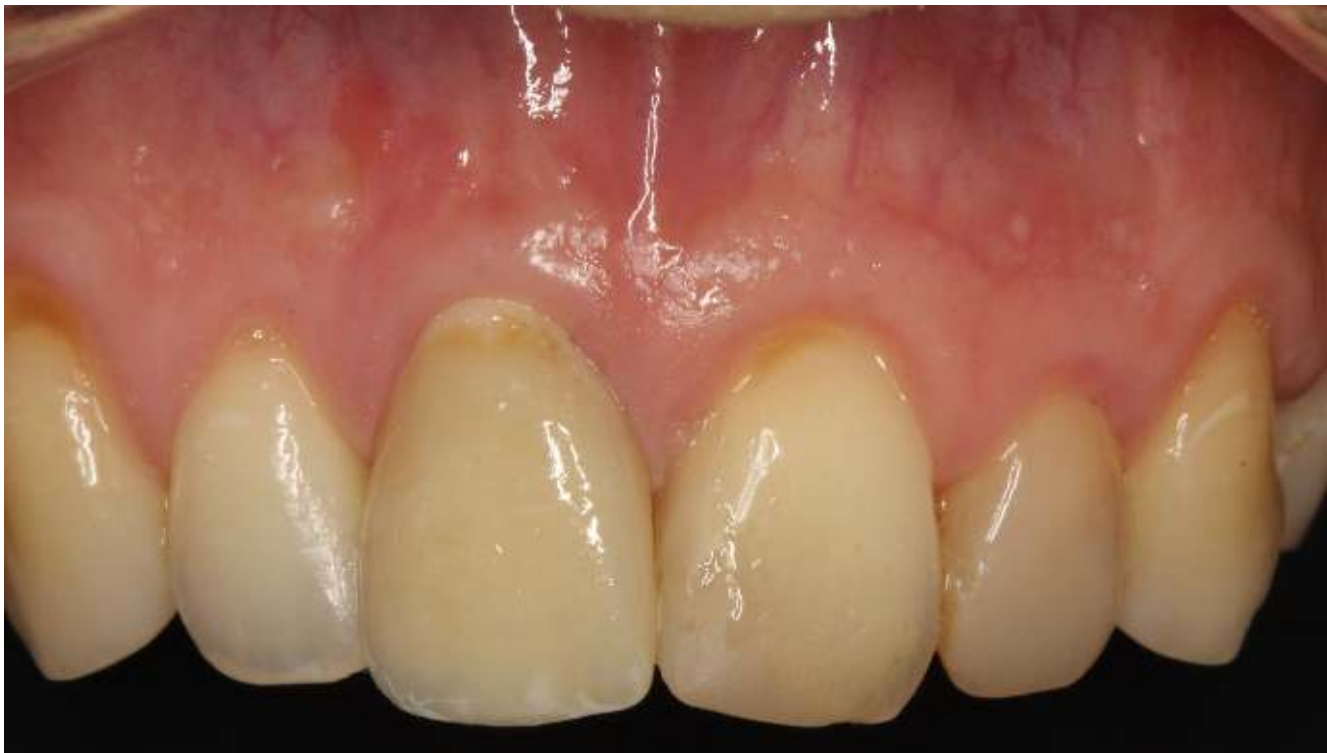

6 maanden follow up

